# Focused Ultrasound for Ablation in Neurosurgery — Present Use and Future Directions

Nina Yoh, MD, MS; Genesis De Los Santos, BA; Masih Tazhibi, BA; Zachary Englander, MD, MS; Angela Lignelli-Dipple, MD; Cheng-Chia Wu, MD, PhD; Gordon Baltuch, MD, PhD

Focused ultrasound (FUS) as a therapeutic modality for the treatment of neurological conditions has seen a rapid expansion over the past decade due to its ability to produce controlled and precise effects non-invasively. FUS has multiple mechanisms of action, but at higher frequencies, thermal ablation is predominant and is capable of precise and controlled lesioning of brain tissue. In particular, transcranial magnetic resonance-guided focused ultrasound surgery (MRgFUS), a non-invasive ablative modality has become a well-established tool in functional neurosurgery for movement disorders such as essential tremor (ET) and Parkinson Disease (PD). Since its FDA approval in 2016, MRgFUS has gained popularity amongst researchers, clinicians, and patients. Ongoing studies to evaluate additional indications are underway. Ongoing clinical trials include treatment of psychiatric illness, chronic pain, and epilepsy. Radiologists should be familiar with the expected neuroimaging findings following treatment and the entities for which this is utilized and being explored.

# A Brief History of Focused Ultrasound

Although ultrasound was discovered in the late 1800s, the invention of FUS is attributed to Johannes Gruetzmacher, who placed curved quartz on a piezoelectric generator to concentrate waves in 1935. Initial trials in humans targeted deep structures for movement disorders, but lesions were imprecise prior to the advent of modern imaging. Furthermore, large portions of skull were removed to mitigate wave distortion and surface heating. In 1998, the use of MRI and a helmet equipped with two arrays and 64 elements was shown to transmit pulsed sonication through a piece of a human skull to induce tissue destruction in an animal model, which catapulted FUS into widespread use.

Since then, myriad developments such as real-time MRI guidance, have improved the safety and efficacy of FUS ablation (Figure 1). As of this writing, three neurological indications have been FDA-approved for MRI-guided FUS (MRgFUS): thalamotomy for ET, thalamotomy for tremor-dominant PD, and pallidotomy for the motor symptoms of PD. Multiple additional indications are currently being investigated (Table 1).

Radiographic findings shortly after FUS ablation have been well characterized as three concentric zones representing target coagulation necrosis (Zone I), cytotoxic edema (Zone II), and perilesional vasogenic edema (Zone III).<sup>3</sup> On T2 images, Zone I is seen as a central hypointense region. Zone II is strongly hyperintense region with a hypointense rim, while Zone III is a diffuse hyperintense region beyond Zone II (Figure 2). These regions appear 24 hours to 1 week after treatment and disappear over 1-3 months, leaving a single, minimally T2 hypointense lesion. This T2 pattern was also observed by researchers evaluating MRgFUS-induced lesions on T2, T1, diffusion weighted imaging, and susceptibility weighted imaging (SWI) at 3, 30, and 180-day timepoints after treatment.<sup>4</sup> Over a longer time horizon, once T2 signal resolves, a shrinking or disappearance of the lesion can continue to be visualized through day 180 on T1 scans. MRgFUS-induced

@Anderson Publishing, Ltd. All rights reserved. Reproduction in whole or part without express written permission is strictly prohibited.

14

Affiliations: Department of Neurological Surgery (Drs Yoh, Englander, Baltuch) and Department of Radiology (Dr Lignelli-Dipple) Columbia University Irving Medical Center; Department of Radiation Oncology (Dr Wu; Ms De Los Santos, Mr Tazhibi), Columbia University Irving Medical Center, and Herbert Irving Comprehensive Cancer Center, New York, New York Conflict of interest/author disclaimer: No conflicts to disclose Source(s) of support: None

Prior publication/presentation: This article was adapted from one that appeared in the December 2022 issue of Applied Radiation Oncology.

**Figure 1.** Timeline of focused ultrasound development and use from 1940 to 2021. AD = Alzheimer disease; ALS = amyotrophic lateral sclerosis; BBB = blood-brain barrier; BBBO = blood-brain barrier opening; DMG = diffuse midline glioma; FDA = US Food and Drug Administration; GBM = glioblastoma; MRgFUS = magnetic resonance-guided focused ultrasound; OCD = obsessive-compulsive disorder.

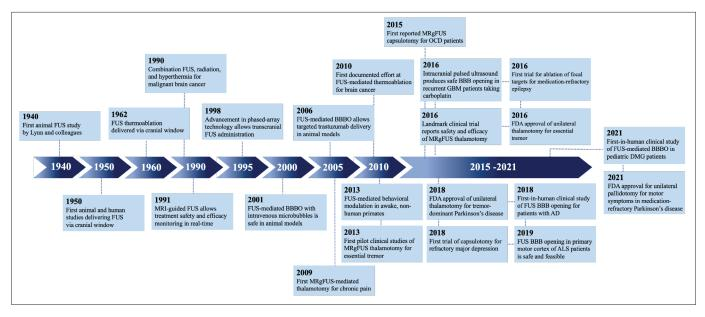

lesions have the most longevity on SWI, which is sensitive to even subtle hemosiderin remnants caused by the initial treatment.

# Mechanism of Action for Ablation

The ablative action of focused ultrasound is dependent on frequency, which leads to either thermal or mechanical tissue destruction. At higher frequencies (~650 kHz), thermal ablation is predominant. The United States Food and Drug Administration (FDA) -approved hemispherical transducer (ExAblate 4000; Insightec, Inc) can achieve peak temperatures of 51°C to 60°C under continuous visual MR-guidance and MR-thermometry with an accuracy of <2mm.

High incident angles (>20°) prohibit targets closer to the skull from successful treatment; thermal ablation can only be applied to more central brain regions. Thick and poorly homogeneous skulls limit the penetration of ultrasound. Preoperative CT is obtained to assess patient-specific metrics such as skull thickness and skull homogeneity as quantified by skull density ratio (SDR). An SDR below 0.4 is considered inconducive to optimal thermal lesioning and FDA-labeling includes only patients with an SDR of 0.4 or higher.

At a single-center study, 50% of patients evaluated had a skull score under 0.4, suggesting that a significant number of patients may be ineligible for MRgFUS owing to skull characteristics.

Lower frequencies (around 220 kHz) produce therapeutic mechanical energy by interacting to rapidly expand and contract entrapped gas in a process called cavitation. Cavitation to the point of tissue destruction is focal and leaves the surrounding tissue intact. Lower frequencies are less susceptible to acoustic absorption and higher incident angles, expanding the potential reach of MRgFUS to the entire intracranial space. This remains an area of active research.

# Current FDA-approved Indications

MRgFUS ablation has become a well-established tool in functional

neurosurgery for movement disorders such as ET and PD. Given the small size of tissue targets and their central location within the skull, as well as an aged patient population with higher operative risk, movement disorders approximate ideal indications for noninvasive thermal ablation.

#### **Essential Tremor**

In July 2016, thalamotomy for refractory ET became the first FDA-approved intracranial use of MRgFUS. Essential tremor is the most common cause of action tremor in adults and remains progressive with no disease-modifying agents. Current first-line treatment for the condition consists of medical therapy; however, approximately 30% of patients see no therapeutic benefit.

Second-line treatment includes combination drug therapy. Patients failing adequate trials of medical therapy may be offered surgical options, which include treating the ventral intermediate nucleus of the thalamus with deep brain stimulation (DBS) or thalamotomy. Treatment is largely unilateral owing to concerns for increased complications with bilateral

# Table 1. Current Clinical Trials of Focused Ultrasound for Intracranial Ablation

TRIAL NAME	LOCATION
Essential Tremor (ET)	
Bilateral Treatment of Medication Refractory ET	The Ohio State Medical Center, Ohio, United States
A Second Magnetic Resonance Guided Focused Ultrasound Thalamotomy for ET	Sunnybrook Health Sciences Centre, Ontario, Canada
Bilateral ET Treatment With FUS	Toronto Western Hospital, University Health Network, Ontario, Canada
Transcranial Ultrasound Therapy of ET	Pitié-Salpêtrière Hospital, Paris, France
ExAblate Transcranial MRgFUS for the Management of Treatment- Refractory Movement Disorders	"Sunnybrook Health Sciences Centre, Ontario, Canada Toronto Western Hospital, Ontario, Canada"
Parkinson's Disease (PD)	
ExAblate Pallidotomy for Medically-Refractory Dyskinesia Symptoms or Motor Fluctuations of Advanced PD	Multicenter: United States, Canada, Israel, Italy, Korea, Spain, Taiwan, UK
ExAblate Transcranial MRgFUS of the Subthalamic Nucleus for Treatment of PD	University of Virginia, Virginia, United States
MRgFUS Pallidothalamic Tractotomy for Therapy-Resistant PD	Chinese PLA General Hospital, Beijing, China
A Clinical Trial for the Safety and Effect of MRGuided FUS Subthalamotomy for Medication Refractory PD	Osaka University Hospital, Osaka, Japan
Obsessive-compulsive Disorder (OCD)	
The Use of Transcranial Ultrasound Treatment of OCD	Neurological Associates of West LA, California, United States
Trial of MR-guided Focused Ultrasound (MRgFUS) Bilateral Capsulotomy for the Treatment of Refractory OCD	"Foothill Medical Centre, Alberta, Canada Sunnybrook Health Sciences Centre, Ontario, Canada"
Depression / Anxiety	
The Use of Transcranial Focused Ultrasound for the Treatment of Depression and Anxiety	Neurological Associates of West LA, California, United States
The Impact of Focused Ultrasound Thalamotomy of the Anterior Nucleus for Focal-Onset Epilepsy on Anxiety	The Ohio State University, Ohio, United States
Trial of MR-guided Focused Ultrasound for Treatment of Refractory Major Depression	Sunnybrook Health Sciences Centre, Ontario, Canada
Pain	
Feasibility Study of ExAblate Thalamotomy for Treatment of Chronic Trigeminal Neuropathic Pain	University of Virginia, Virginia, United States
MR Guided Focused Ultrasound (FUS) for the Treatment of Trigeminal Neuralgia	University of Maryland Medical Center, Maryland, United States
Feasibility Study of ExAblate Thalamotomy for Treatment of Chronic Trigeminal Neuropathic Pain	"Univ. of Maryland School of Medicine, Maryland, United States Univ. of Maryland Medical Systems, Maryland, United States"
Multimodal MRI for MRgFUS Central Lateral Thalamotomy in Neuropathic Pain	Chinese PLA General Hospital, Beijing, China
Focused Ultrasound (FUS) Mesencephalotomy for Head & Neck Cancer Pain	University of Virginia UVA Health, University Hospital, Virginia, United States
Epilepsy	
A Pilot Study: Focused Ultrasound Thalamotomy for the Prevention of Secondary Generalization in Focal Onset Epilepsy	The Ohio State University, Columbus, Ohio, United States
MR-Guided Focused Ultrasound in the Treatment of Focal Epilepsy	"Stanford University Medical Center, California, United States University of Kansas Medical Center, Kansas, United States Mayo Clinic, Minnesota, United States University of Virginia, Virginia, United States"

16

**Figure 2.** Axial T2 image after MRgFUS treatment demonstrating central Zone I and peripheral Zone II/III findings in the left thalamus.

thalamotomy, but recent evidence suggests a bilateral staged plan can be safe and effective. Essential tremor remains the subject of numerous active clinical trials to expand and optimize its treatment.

#### **Parkinson Disease**

Parkinson disease is the second most common neurodegenerative disease, with a steadily increasing global prevalence. More than 6 million individuals are affected, a 2.5-fold increase over the past generation.

This number is projected to double again by 2040, even to as high as 17 million, given increasing longevity, declining smoking rates, and increasing industrialization. In 1960, 50 patients with PD were among the first treated with FUS, a 14-hour procedure that required craniotomy, with only temporary improvement at best.

As the drug L-dopa was developed, medical management became primary. In 2018, thalamotomy for tremor-dominant PD received FDA approval, becoming the only additional

Figure 3. Intracranial targets for magnetic resonance-guided focused ultrasound ablation include thalamotomy, pallidotomy and pallidothalamic tractotomy for Parkinson's disease (PD); anterior capsulotomy for major depressive disorder (MDD), and thalamotomy for chronic pain and essential tremor.

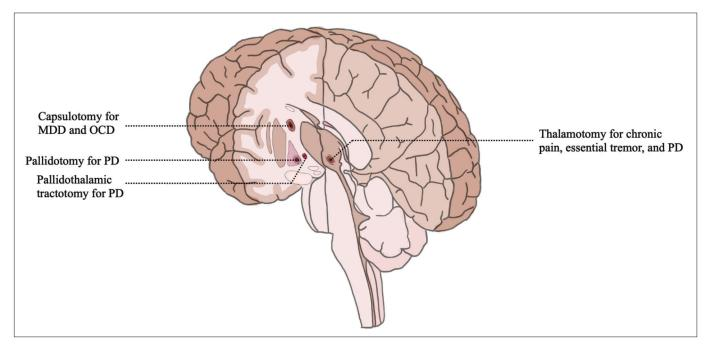

intracranial indication for FUS.

For patients with treatment-resistant PD, DBS has largely replaced conventional lesioning. The internal globus pallidus is commonly targeted in DBS, but its lateral location can be challenging for thermoablation. Nevertheless, MRgFUS pallidotomy has been shown to decrease tremor and improve motor function; FDA approval for pallidotomy has been granted.

A promising area of study is lesioning of the pallidothalamic tract for chronic therapy-resistant PD. A recent small study showed significant reductions in tremor and rigidity. Currently, multiple clinical trials are underway worldwide to study thermoablation targets for PD.

### **Frontier Indications**

#### **Psychiatric Diseases**

MRgFUS capsulotomy is being studied as a potential treatment for obsessive-compulsive disorder (OCD), depression, and anxiety. Obsessive compulsive disorder is related to an imbalance of excitatory and inhibitory pathways in the corticostriatal-thalamocortical circuit. MRgFUS treatment has focused on the anterior limb of the internal capsule. Two trials studied MRgFUS anterior capsulotomy for medically refractory OCD with moderate reduction in symptomatology in some patients.

Major depressive disorder (MDD) is highly prevalent and treatment-refractory in one-hird of patients and is often comorbid with anxiety and other psychiatric illness. It is a heterogeneous disorder, implicating numerous structural and functional brain circuits, with historical surgical targets including the internal capsule, anterior cingulate, subcaudate tracts, and limbic system.

Clinical trials are underway to further evaluate the efficacy of MRgFUS for MDD and anxiety.

#### **Chronic Pain**

Pain lasting more than three months may be as high as 10% in the US population. Focused ultrasound was approved by the FDA in 2012 for the treatment of pain from osseous metastases, and clinical trials to investigate intracranial applications of MRgFUS for pain are ongoing.

Anterior cingulate, brainstem, spinal cord, and pituitary gland targets have all been considered, but the thalamus remains a principal target given its role in the relay of ascending nociceptive input from neurons of the spinal thalamic tract to key cortical areas. Bilateral central lateral thalamic nuclei thermoablation in a small study produced pain relief in >50% of subjects at 1 year.

Treatment of the neuropathic pain associated with trigeminal neuralgia with MRgFUS bilateral medial thalamotomy is being studied.

Chronic pain is a heterogeneous disease with multifactorial effectors, and while MRgFUS will not be a cure-all it will likely join the broad armamentarium of medical, percutaneous, and surgical treatments.

#### Epilepsy

Two clinical trials of MRgFUS in epilepsy are ongoing: one to investigate ablation of the anterior nucleus of the thalamus to prevent secondary generalization in focal onset epilepsy; the other in patients with comorbid moderate-to-severe anxiety. MRgFUS for epilepsy remains a nascent field for study.

# Conclusion

Since its FDA approval in 2016, FUS has gained popularity among researchers, clinicians, and patients. Its utility is particularly relevant in neurological diseases where small, deep lesions provide a large effect in a multitude of pathological conditions (Figure 3). MRgFUS thalamotomy for ET and thalamotomy or pallidotomy for PD are becoming increasingly common. Initial studies of safety and efficacy for additional indications ranging from depression to neuropathic pain are encouraging and may soon garner regulatory approval.

Given the aging US population as well as the growing prevalence of diseases considered for treatment, MRgFUS should solidify its role as a noninvasive ablative therapeutic option for an increasing number of patients. Diagnostic and interventional radiologists should be familiar with the appearances of lesions on neuroimaging studies and the role this therapeutic modality can play in patient care.

#### References

1) Harary M, Segar DJ, Huang KT, Tafel IJ, Valdes PA, Cosgrove, GR. Focused ultrasound in neurosurgery: a historical perspective. *Neurosurgical Focus FOC.* 2018;44(2):E2.

2) Hynynen K, Jolesz FA. Demonstration of potential noninvasive ultrasound brain therapy through an intact skull. *Ultrasound Med Biol.* 1998;24:275–83.

3) Wintermark M, Druzgal J, Huss DS, et al. Imaging findings in MR imaging-guided focused ultrasound treatment for patients with essential tremor. *AJNR Am J Neuroradiol.* 2014;35:891–896.

4) Keil VC, Borger V, Purrer V, et al. MRI Follow-up after magnetic resonance-guided focused ultrasound for non-invasive thalamotomy: The neuroradiologist's perspective. *Neuroradiology.* 2020;62:1111–1122. doi:10.1007/s00234-020-02433-9.

5) Martin E, Jeanmonod D, Morel A, Zadicario E, Werner B. High-intensity focused ultrasound for noninvasive functional neurosurgery. *Ann Neurol.* 2009;66(6):858-861. doi:10.1002/ana.21801.

6) Chang KW, Rachmilevitch I, Chang WS, et al. Safety and efficacy of magnetic resonance-guided focused ultrasound surgery with autofocusing echo imaging. *Front Neurosci.* 2021;14:592763. doi:10.3389/ fnins.2020.592763.

7) Tsai KW, Chen JC, Lai HC, et al. The distribution of skull score and skull density ratio in tremor patients for MR-guided focused ultrasound thalamotomy. *Front Neurosci.* 2021;15:612940. doi:10.3389/ fnins.2021.612940. 8) Koller WC, Vetere-Overfield B. Acute and chronic effects of propranolol and primidone in essential tremor. *Neurology*. 1989;39(12):1587-8. doi: 10.1212/ wnl.39.12.1587.

9) Iorio-Morin C, Yamamoto K, Sarica C, et al. Bilateral focused ultrasound thalamotomy for essential tremor (BEST-FUS Phase 2 Trial). *Mov Disord.* 2021;36(11):2653-2662. doi: 10.1002/mds.28716.

10) GBD 2016 Neurology Collaborators. Global, regional, and national burden of neurological disorders, 1990-2016: a systematic analysis for the Global Burden of Disease Study 2016. *Lancet Neurol.* 2019;18(5):459-480. doi: 10.1016/S1474-4422(18)30499-X.

11) 1Dorsey ER, Sherer T, Okun MS, Bloem BR. The emerging evidence of the Parkinson pandemic. *J Parkinsons Dis.* 2018;8(s1):S3-S8. doi: 10.3233/JPD-181474.

12) Fry WJ, Fry FJ. Fundamental neurological research and human neurosurgery using intense ultrasound. *IRE Trans Med Electron.* 1960;ME-7:166-181. doi:10.1109/iretme.1960.5008041. 13) Sinai A, Nassar M, Sprecher E, Constantinescu M, Zaaroor M, Schlesinger I. Focused ultrasound thalamotomy in tremor dominant PD: Long-term results. *J Parkinsons Dis.* 2022;12(1):199-206. doi: 10.3233/JPD-212810.

14) Jung NY, Park CK, Kim M, Lee PH, Sohn YH, Chang JW. The efficacy and limits of magnetic resonance-guided focused ultrasound pallidotomy for PD: a Phase I clinical trial. **J Neurosurg.** 2018;1-9. doi:10.3171/2018.2.JNS172514.

15) Health C for D and R. Exablate Model 4000 Type 1.0 and 1.1 System ("Exablate Neuro") – P150038/S014. FDA. Published online January 3, 2022. https://www.fda.gov/ medical-devices/recently-approved-devices/ exablate-model-4000-type-10-and-11-systemexablate-neuro-p150038s014

16) Gallay MN, Moser D, Rossi F, et al. MRg-FUS pallidothalamic tractotomy for chronic therapy-resistant PD in 51 consecutive patients: Single center experience. *Front Surg.* 2020;6:76. doi: 10.3389/fsurg.2019.00076. 17) Kim SJ, Roh D, Jung HH, Chang WS, Kim CH, Chang JW. A study of novel bilateral thermal capsulotomy with focused ul-trasound for treatment-refractory obsessive-compulsive disorder: 2-year follow-up. *J Psychiatry Neurosci.* 2018;43(5):327-337. doi:10.1503/jpn.170188.

18) 18. Volpini M, Giacobbe P, Cosgrove GR, Levitt A, Lozano AM, Lipsman N. The history and future of ablative neurosurgery for major depressive disorder. *Stereotact Funct Neurosurg*. 2017;95(4):216-228. doi:10.1159/000478025.

19) di Biase L, Falato E, Caminiti ML, Pecoraro PM, Narducci F, Di Lazzaro V. Focused ultrasound (FUS) for chronic pain management: Approved and potential applications. *Neurol Res Int.* 2021;2021:8438498. doi:10.1155/2021/8438498

20) InSightec. A Feasibility Study of Focused Ultrasound to Perform Bilateral Medial Thalamotomy for the Treatment of Chronic Trigeminal Neuropathic Pain. clinicaltrials. gov. Published August 10, 2021. Accessed August 19, 2022. https://www.clinicaltrials. gov/ct2/show/NCT03309813.